MD SARDAR

13/12/2022 15:09:52

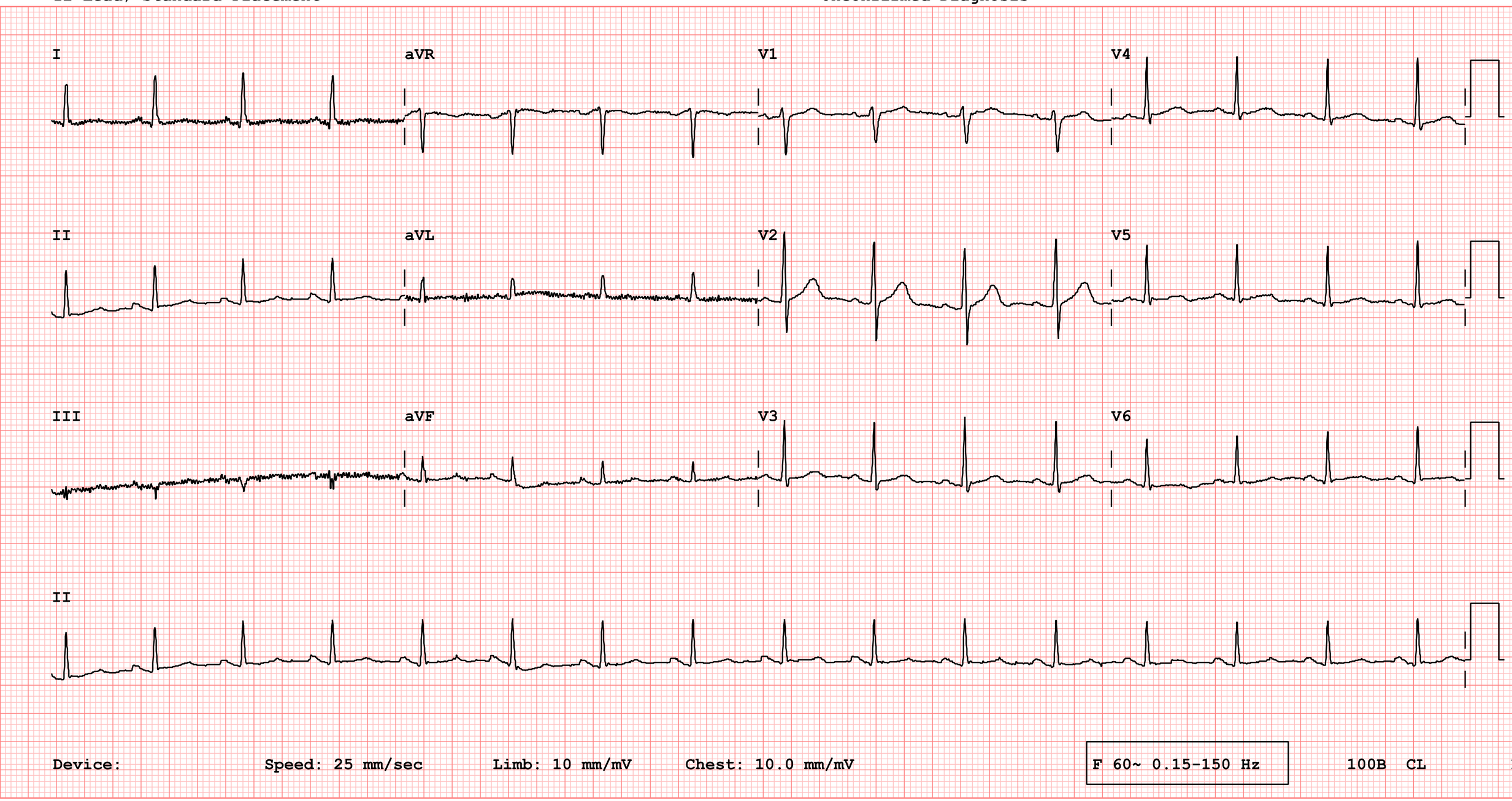
60 Years Male

SRINIVASA HEART CENTRE,HNK,WGL.

| | | | |
|---|---|---|---|
| Rate | 94 | . SINUS RHYTHM.....normal P axis, V-rate 50- 99 | |
| RR | 638 | . ABNORMAL R-WAVE PROGRESSION, EARLY TRANSITION.....QRS area>0 in V2 | |
| PR | 137 | | |
| QRSD | 82 | | |
| QT | 336 | | |
| QTcB | 421 | | |
| QTcF | 390 | | |
| --AXIS-- | | | |
| P | 51 | | |
| QRS | 23 | - OTHERWISE NORMAL ECG - | |
| T | 49 | | |

12 Lead; Standard Placement

Unconfirmed Diagnosis




Device: Speed: 25 mm/sec Limb: 10 mm/mV Chest: 10.0 mm/mV F 60~ 0.15-150 Hz 100B CL P?